

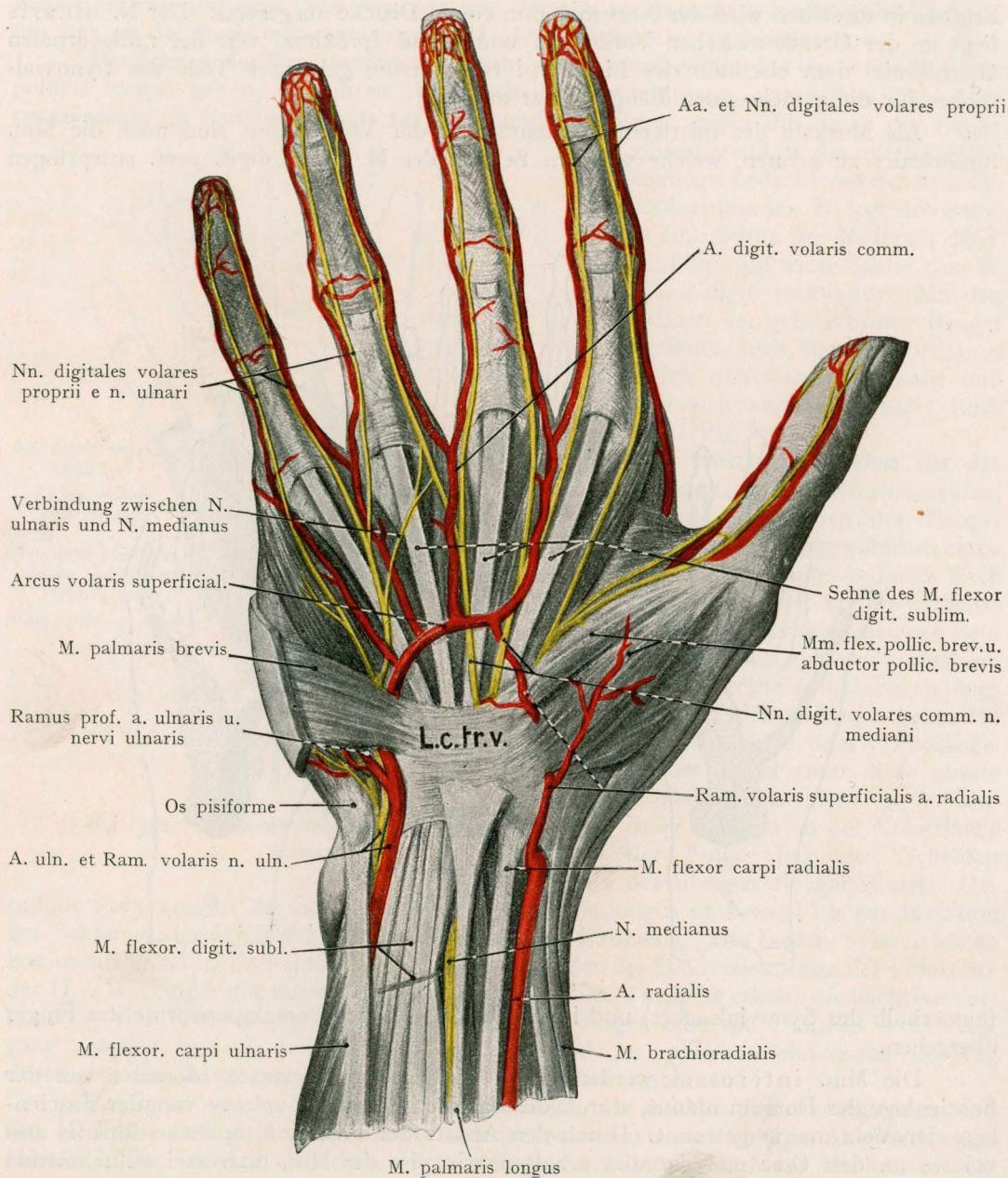


Fig. 574. Vola manus nach Entfernung der Aponeurosis palmaris.
 L. c. tr. v. Lig. carpi transversum volare.